



## **Appendix 1**

**This appendix was part of the submitted manuscript and has been peer reviewed.  
It is posted as supplied by the authors.**

Appendix to: Isbister GK, Sellors KS, Beckmann U, et al. Catecholamine-induced cardiomyopathy resulting from life-threatening funnel-web spider envenoming. *Med J Aust* 2015; 203: 302-304. doi: 10.5694/mja15.00279.

**Appendix 1:** Electrocardiogram on admission for case 1 on admission and on final follow up at 12 weeks (A and B) and case 2 on admission (C).

A



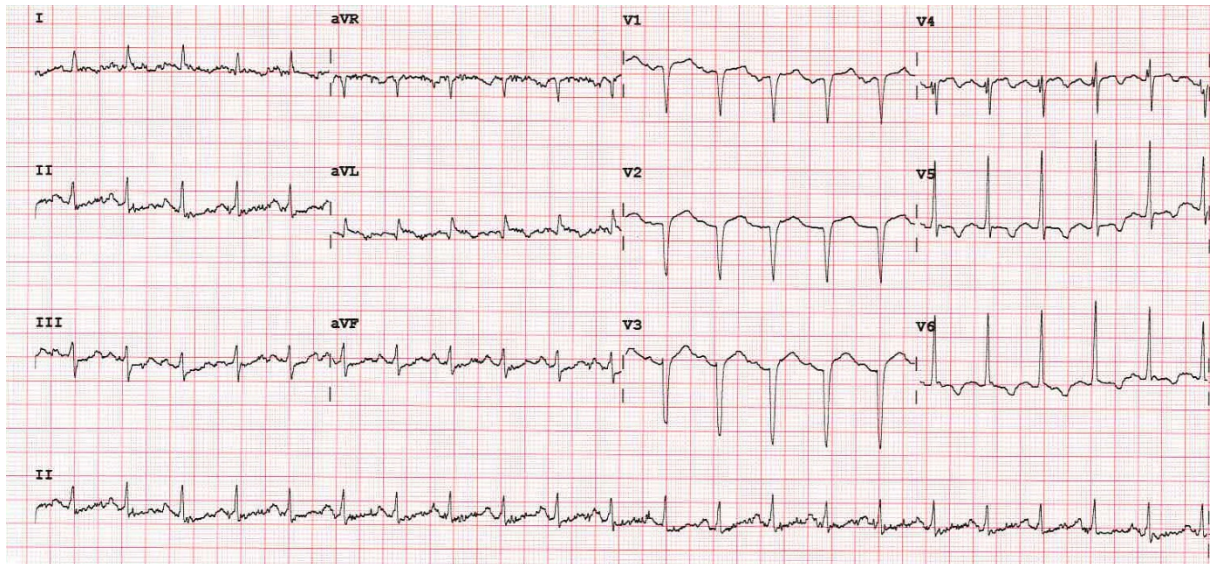

B



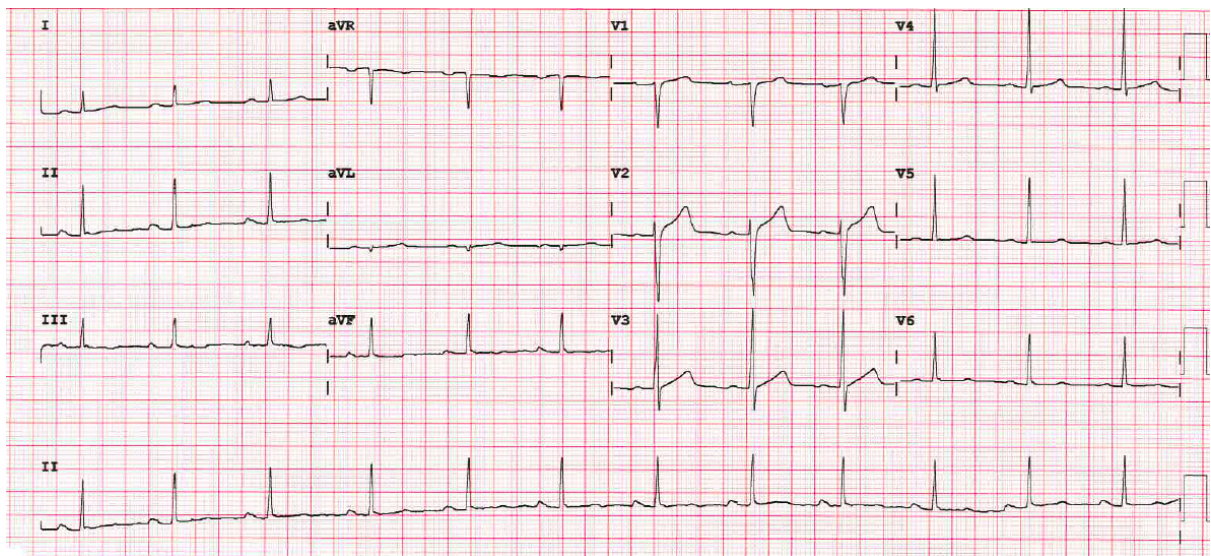

C

